Transthorakale Echokardiographie bei Kindern und Jugendlichen

Standard-Schnittebenen und Dokumentation

Arbeitsgruppe Pädiatrische Kardiologie
Österreichische Gesellschaft für
Kinder- und Jugendheilkunde

Suprasternale Schnittebenen



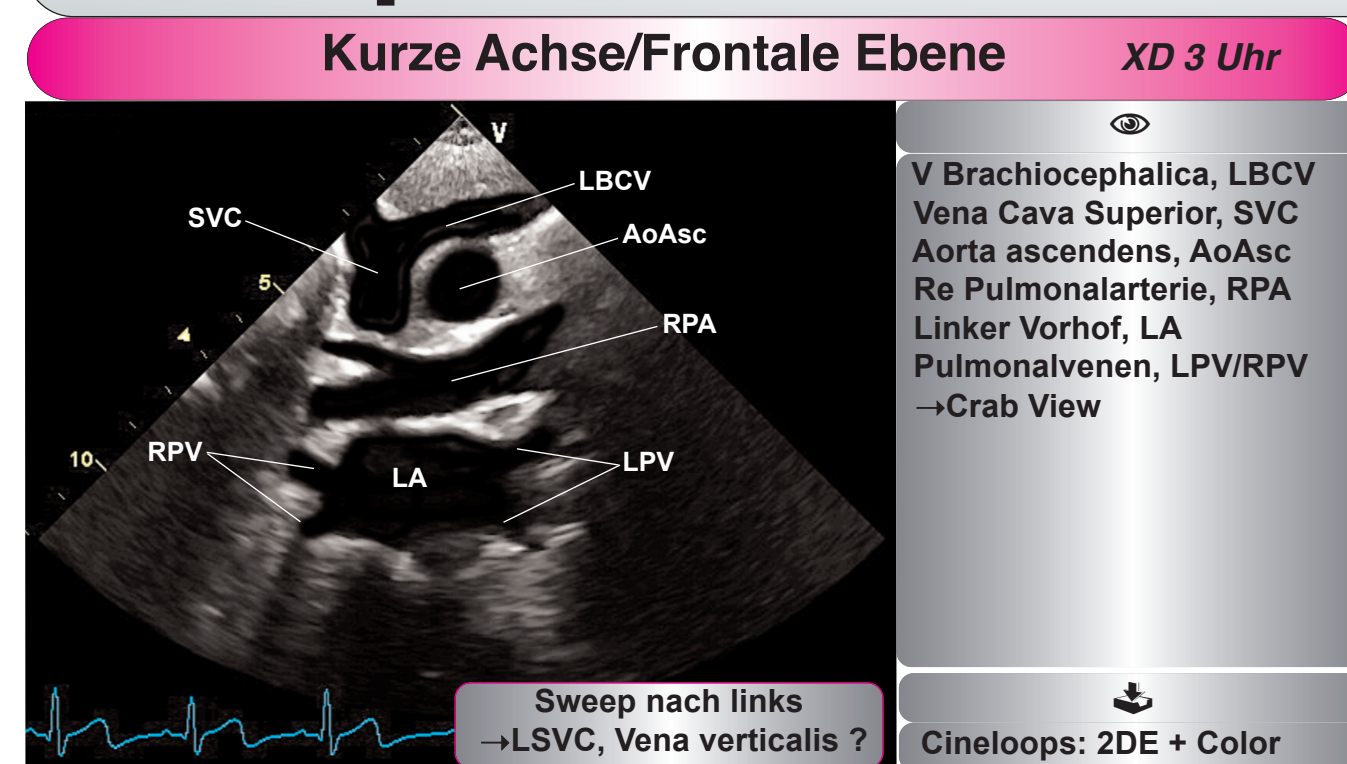

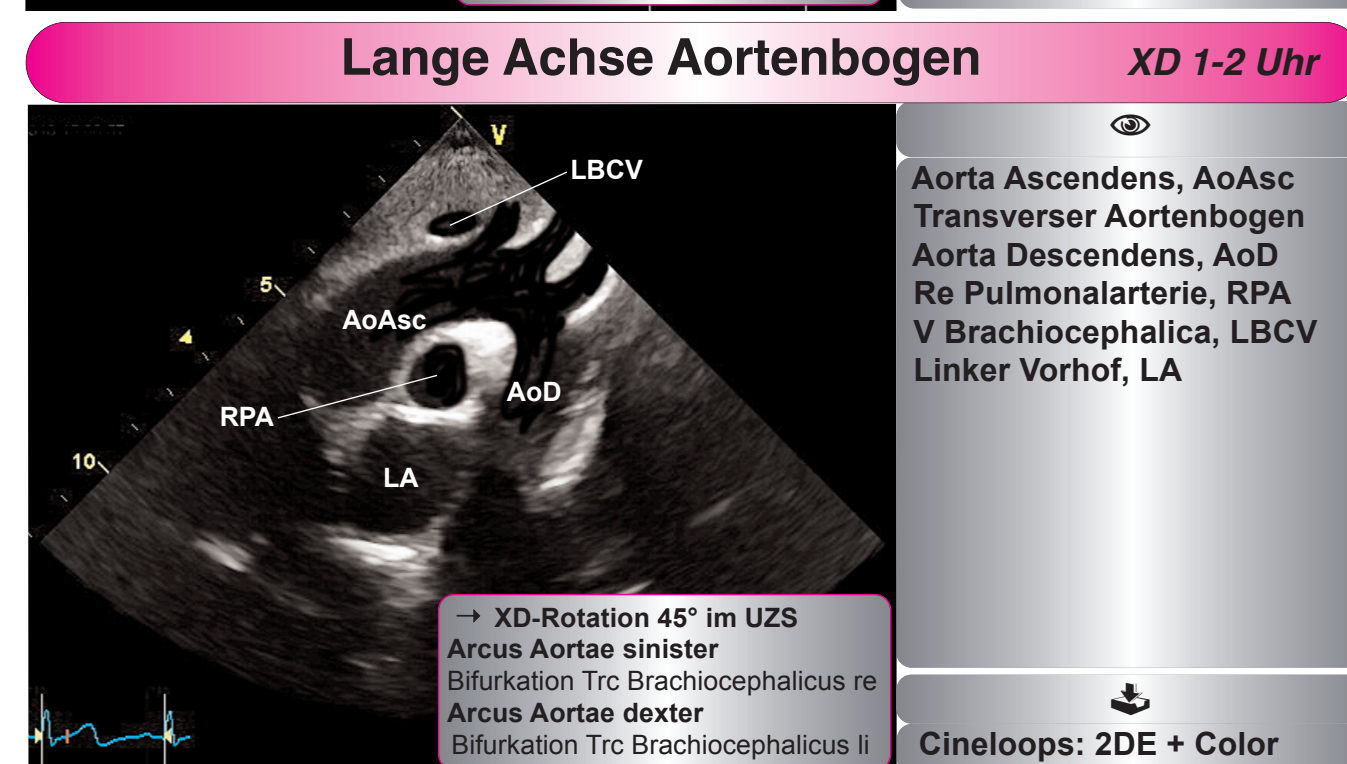

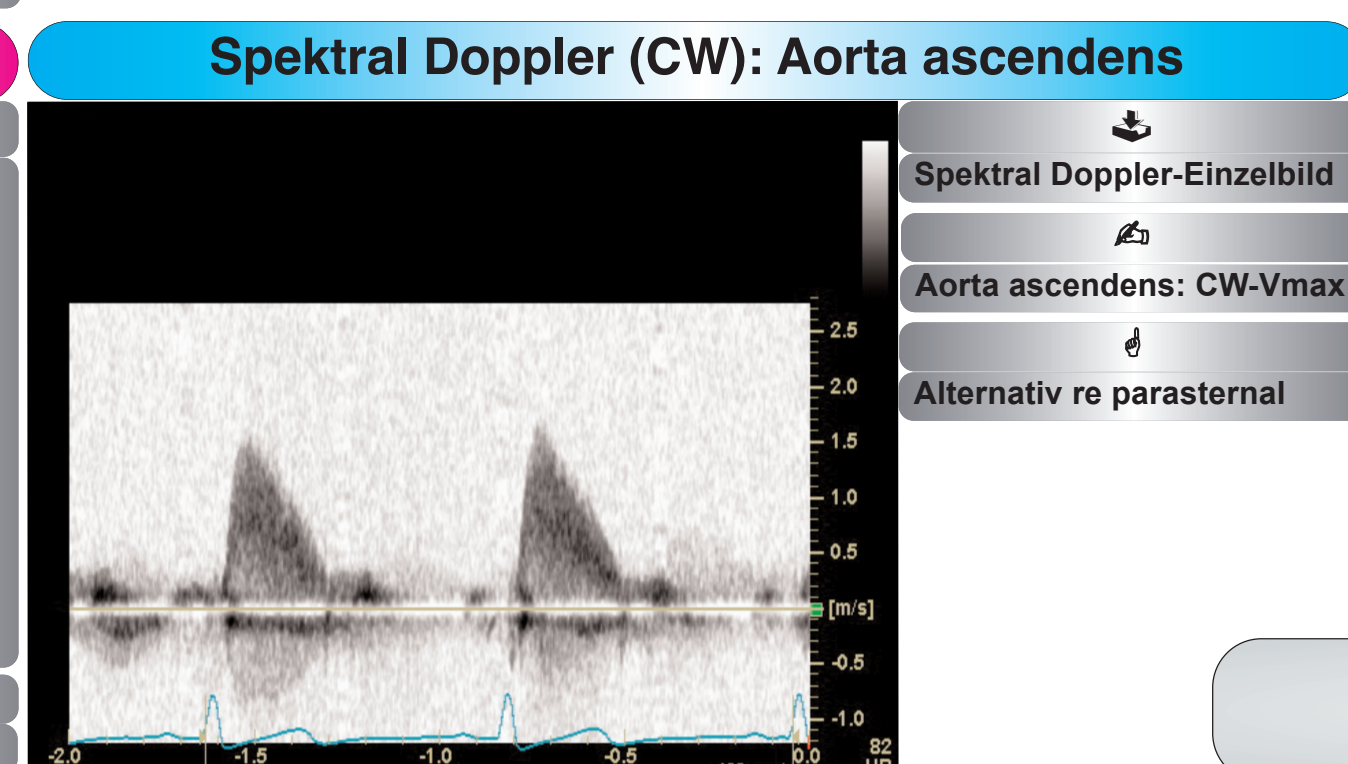

Hohe parasternale Schnittebenen

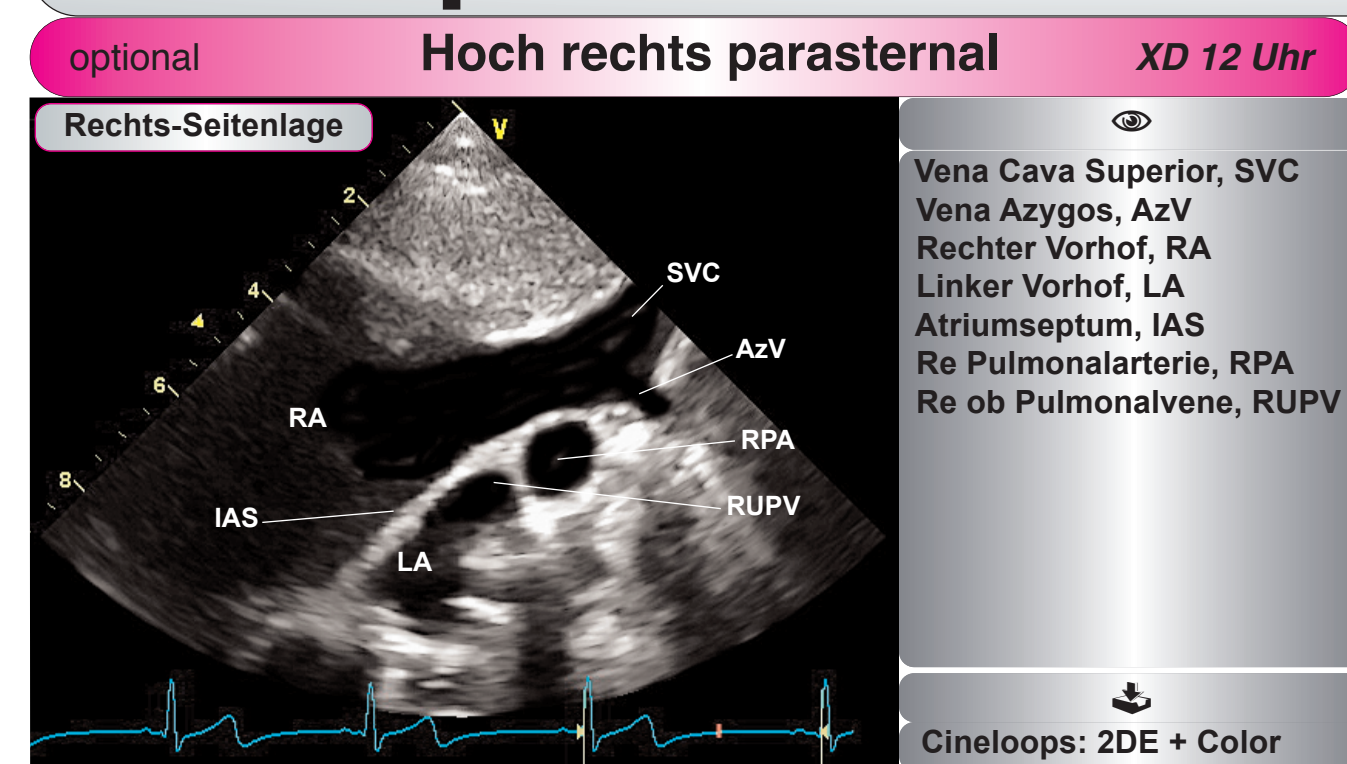

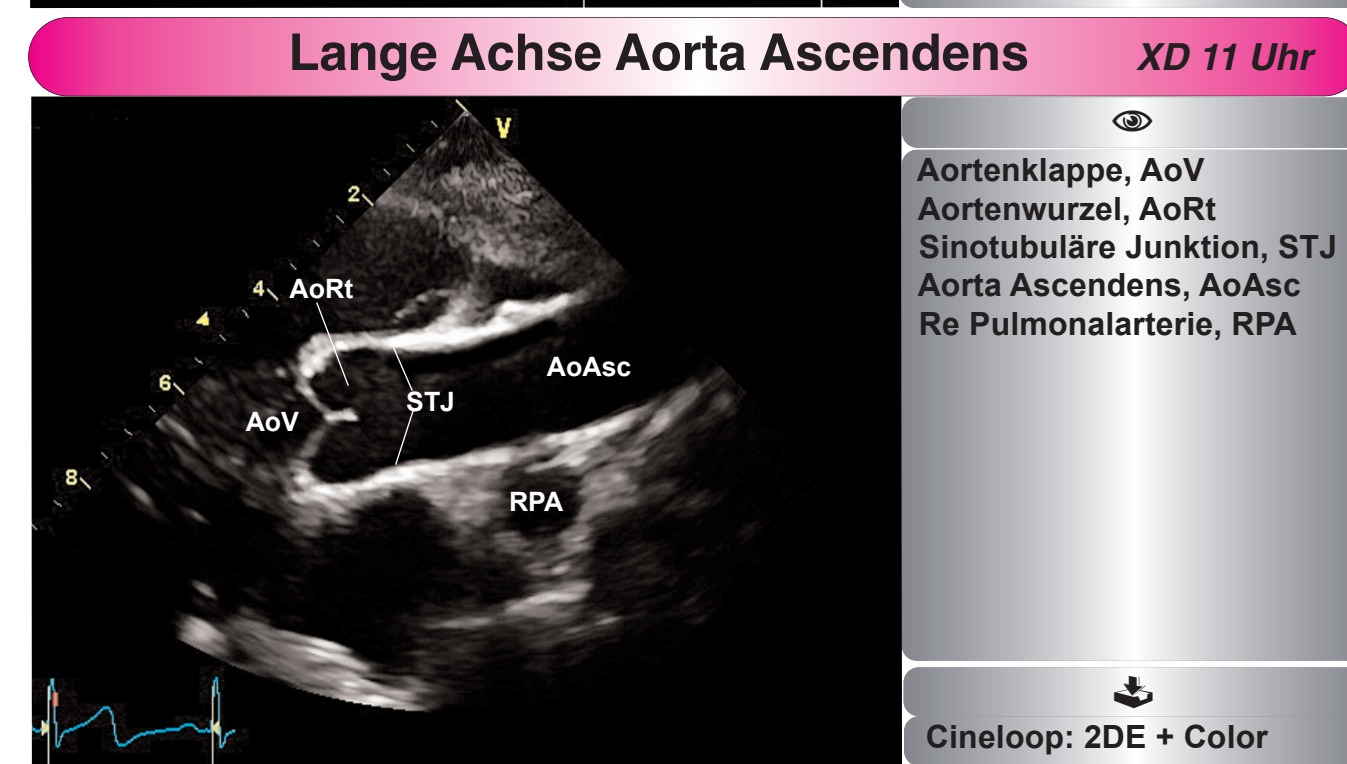

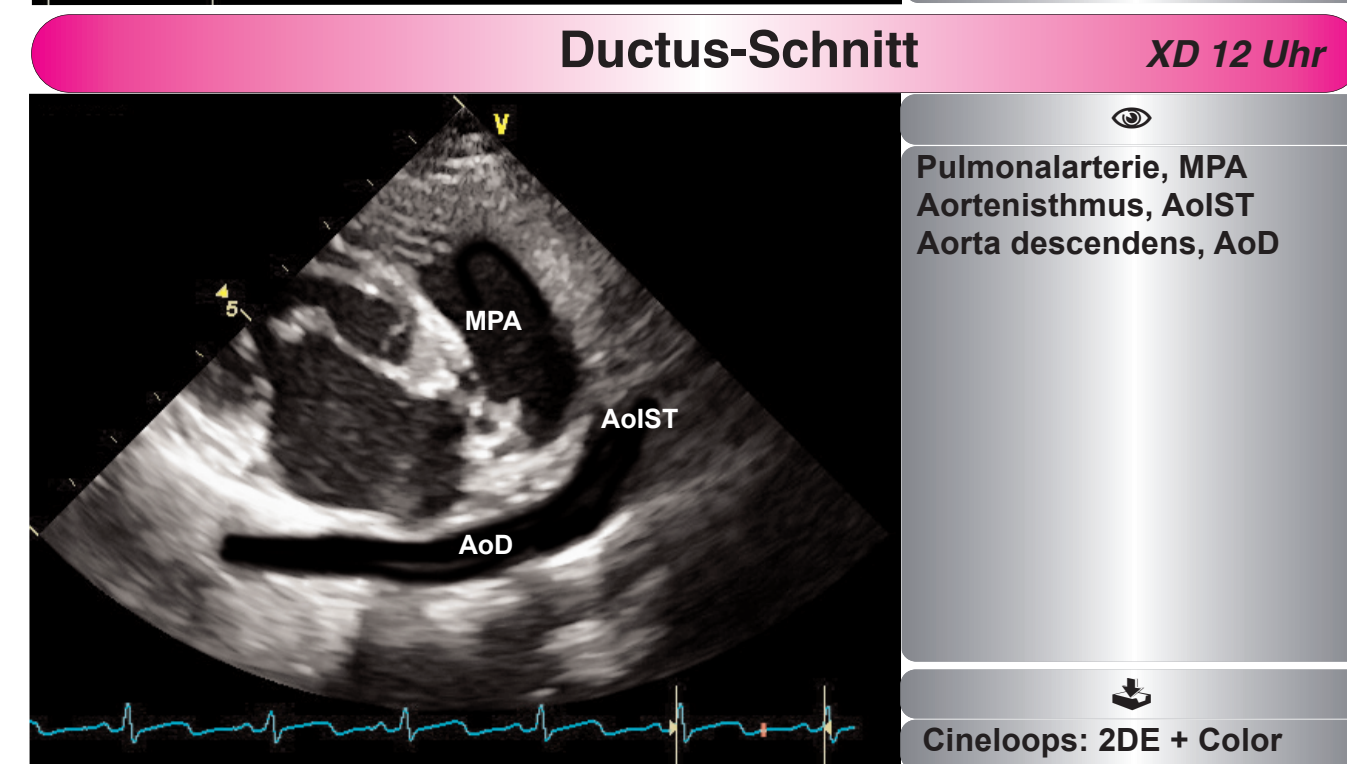

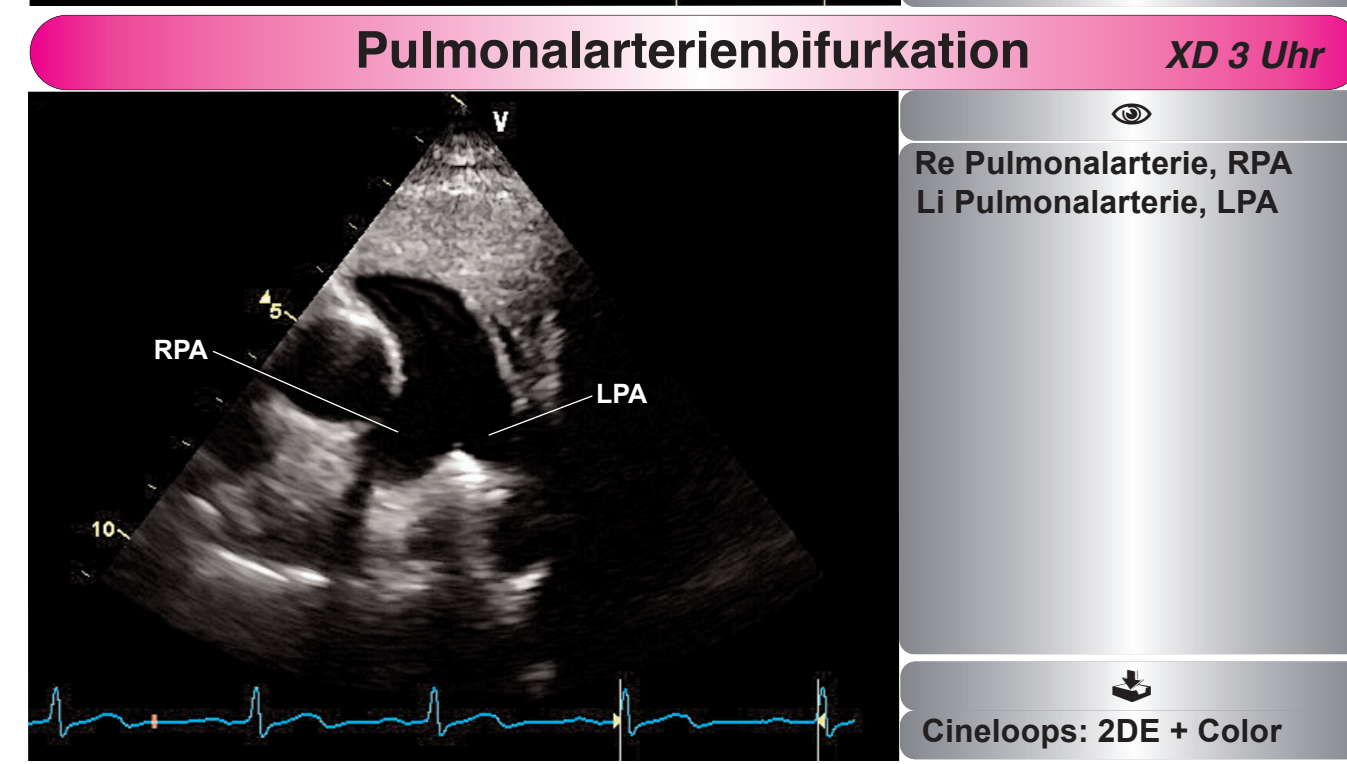

Parasternale Schnittebenen

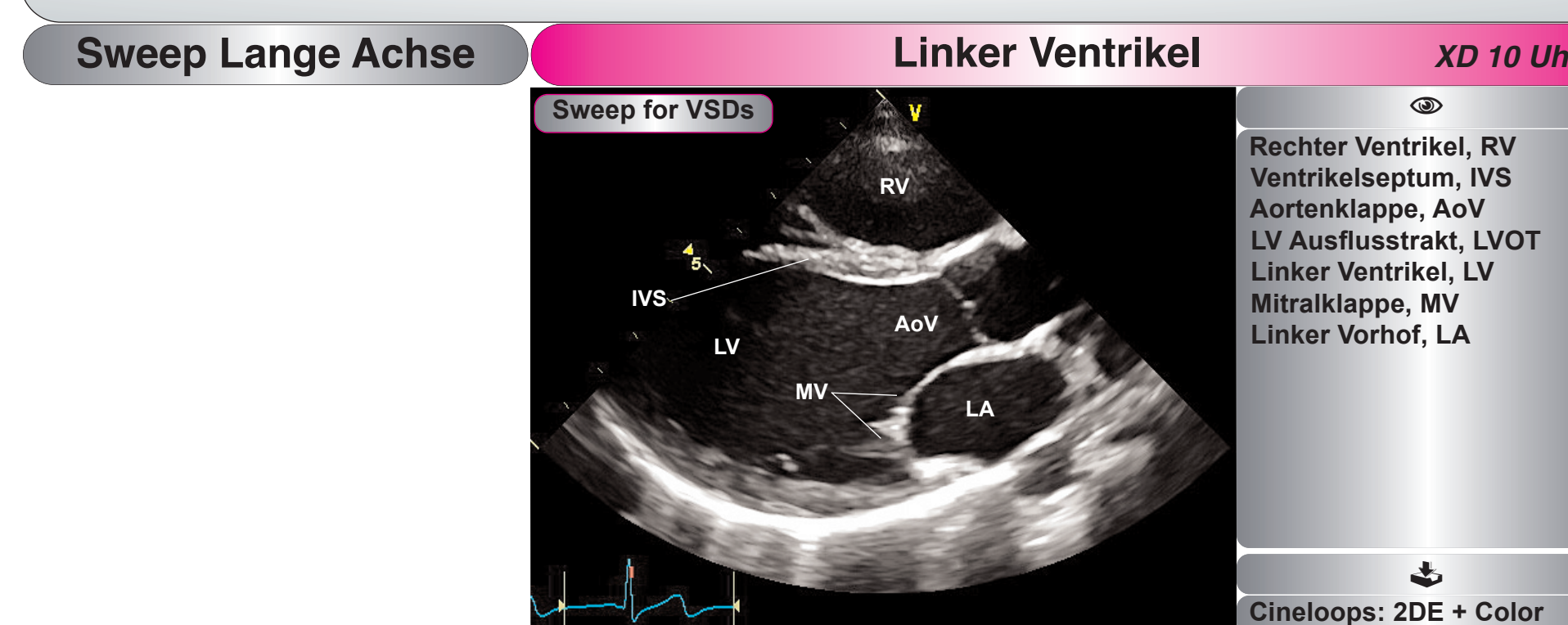

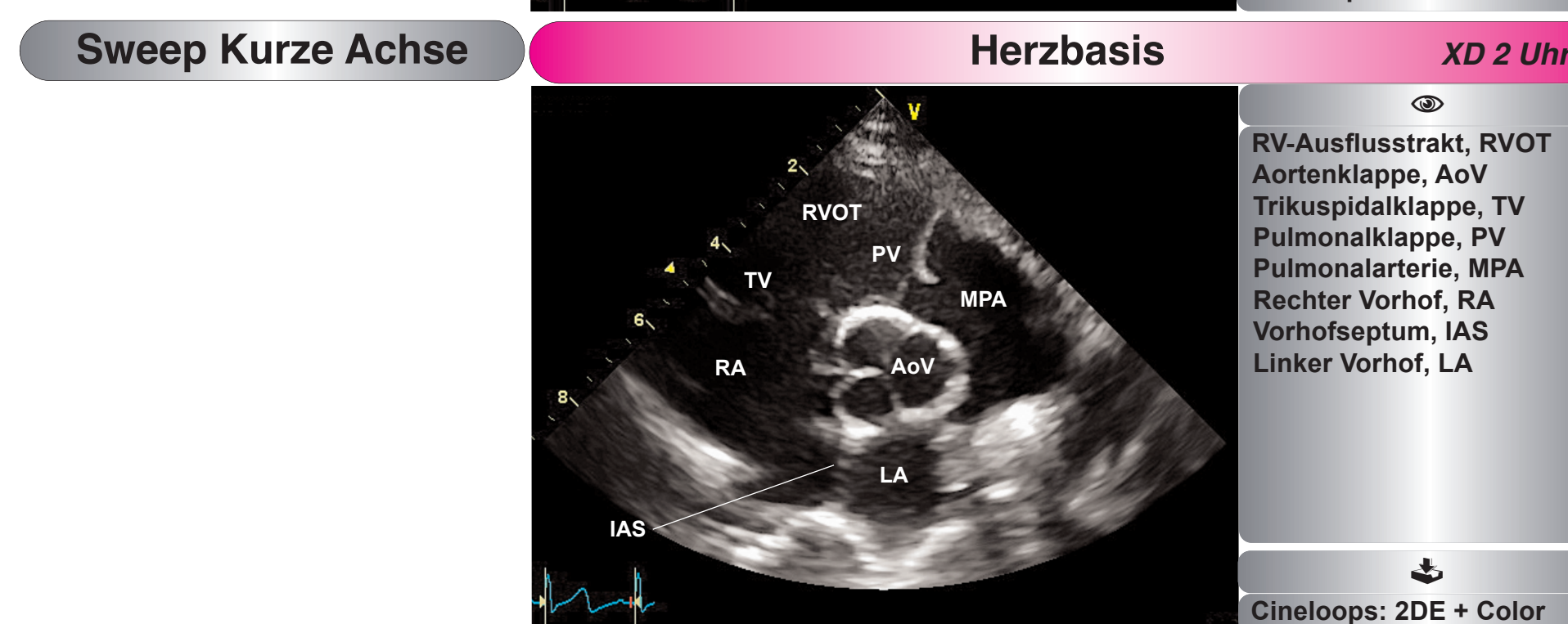

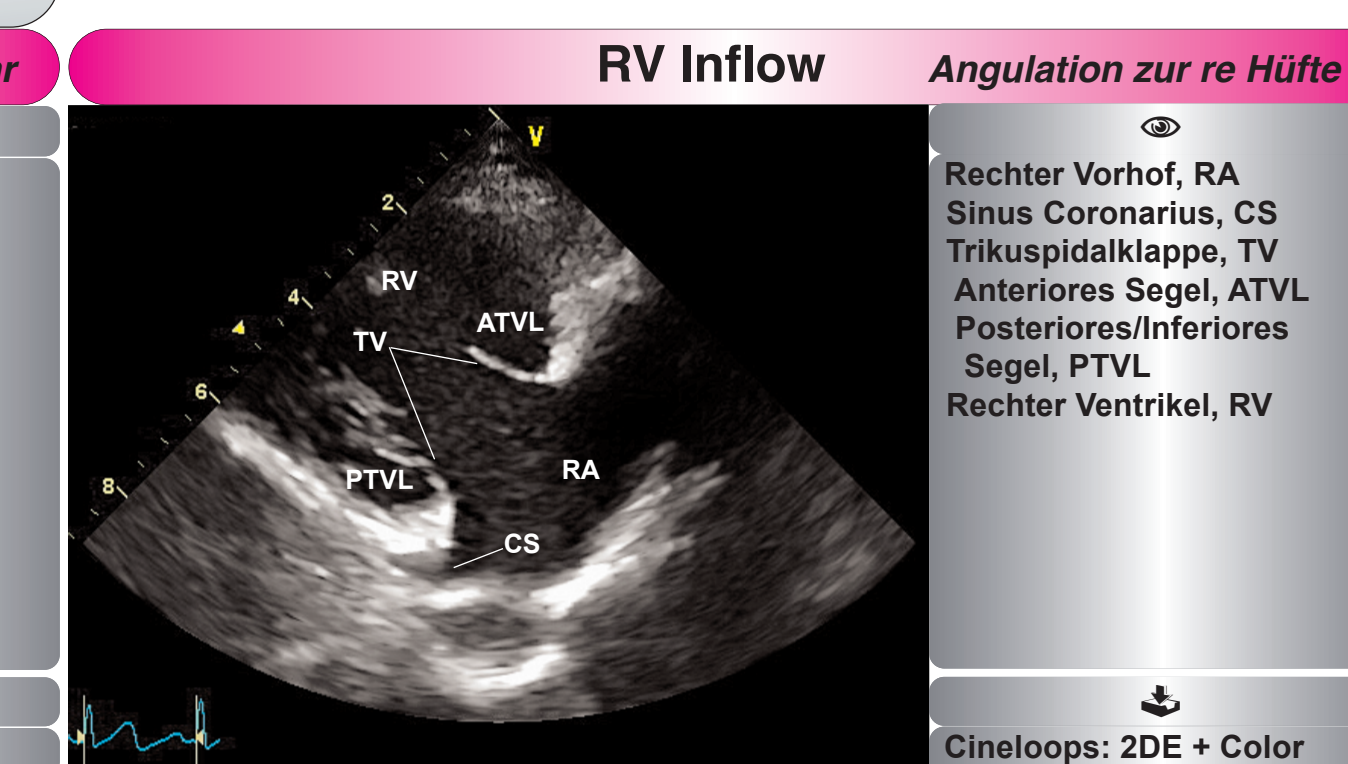

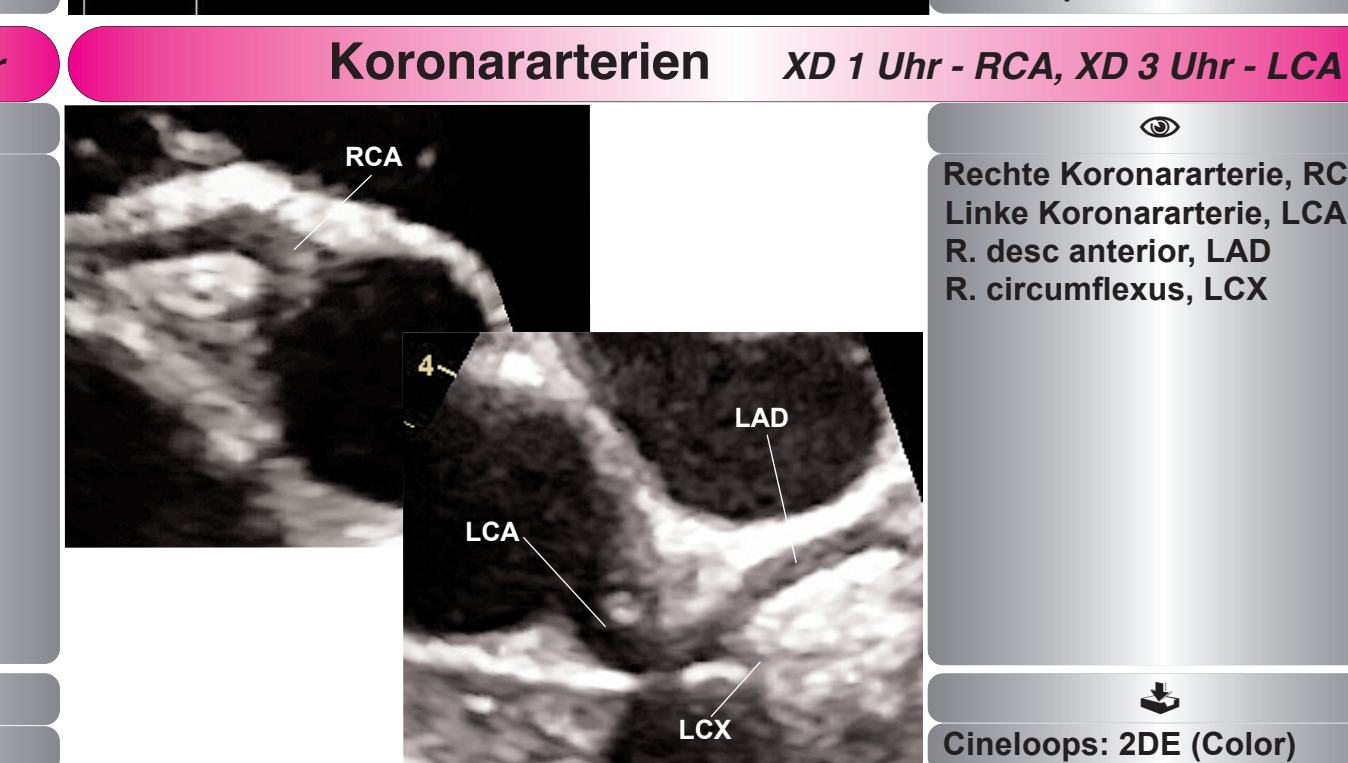

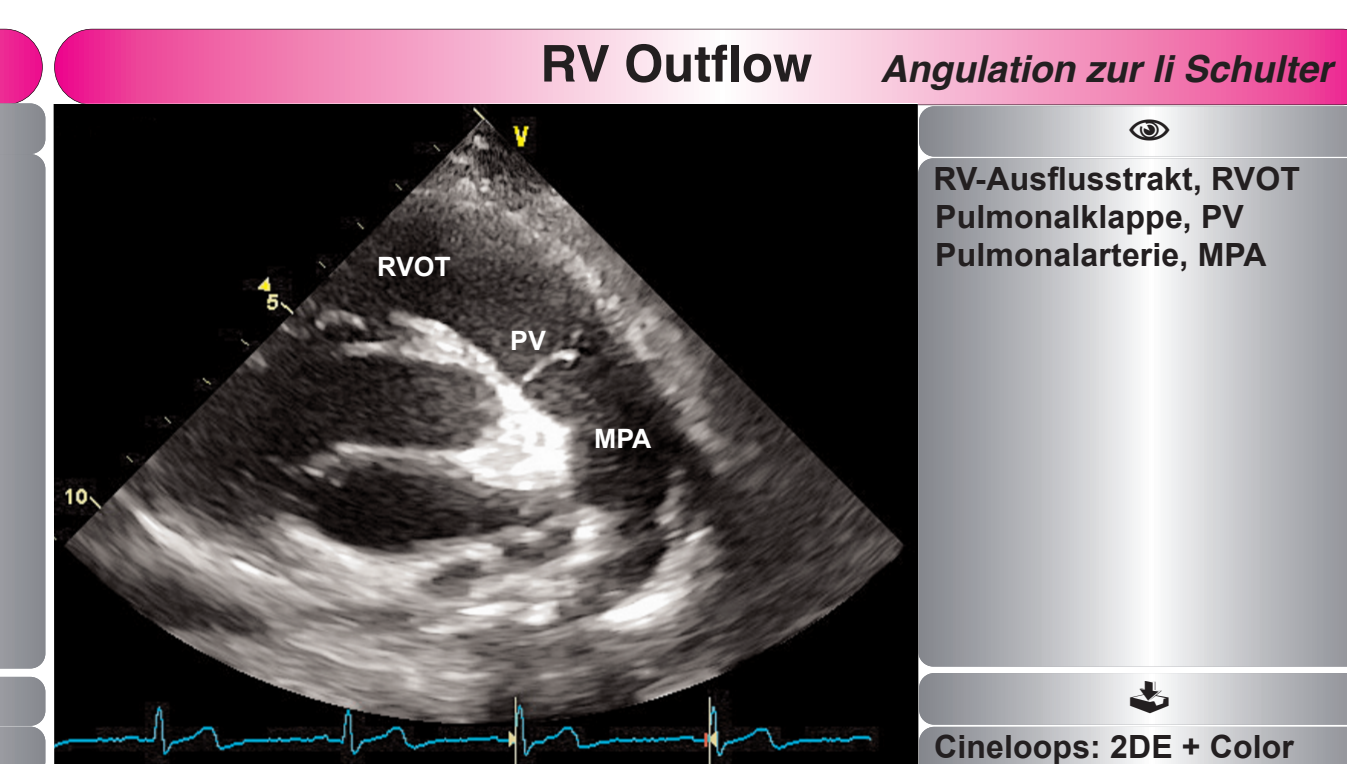

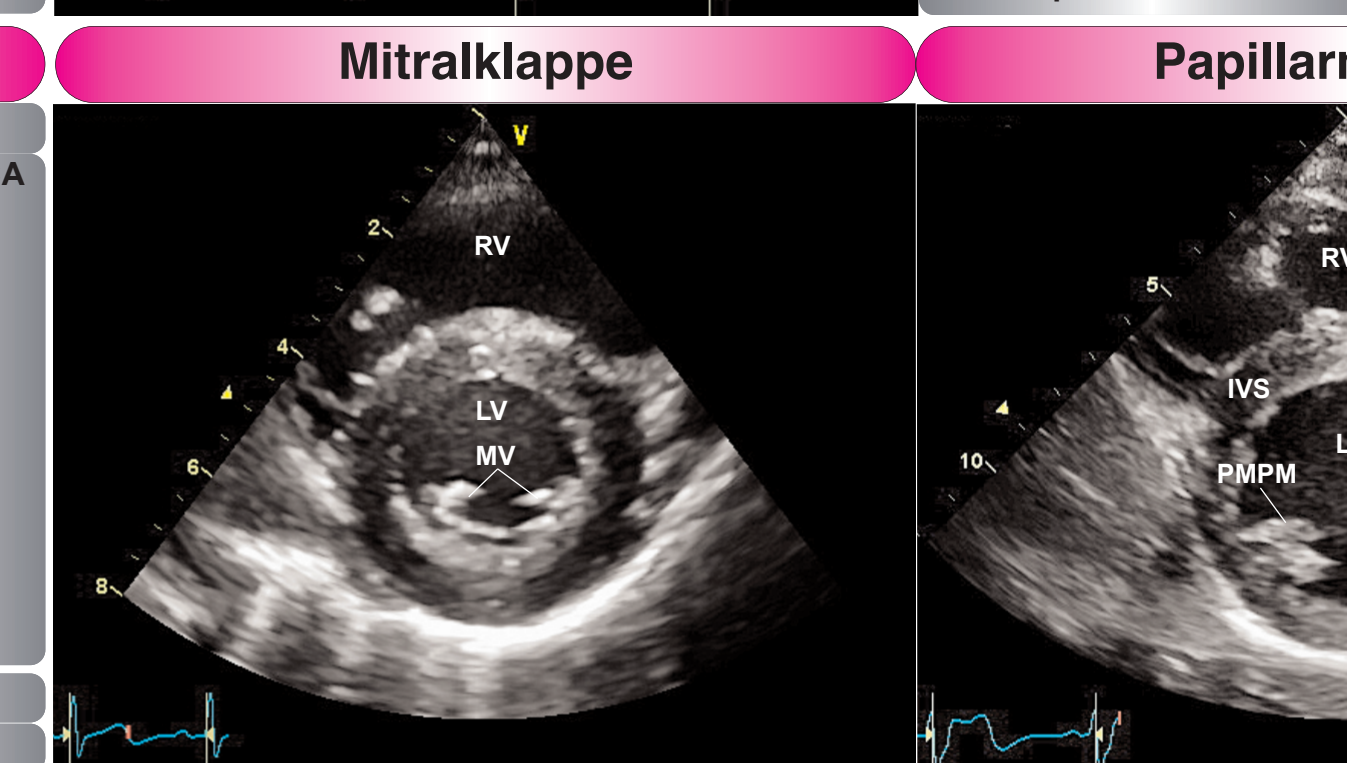

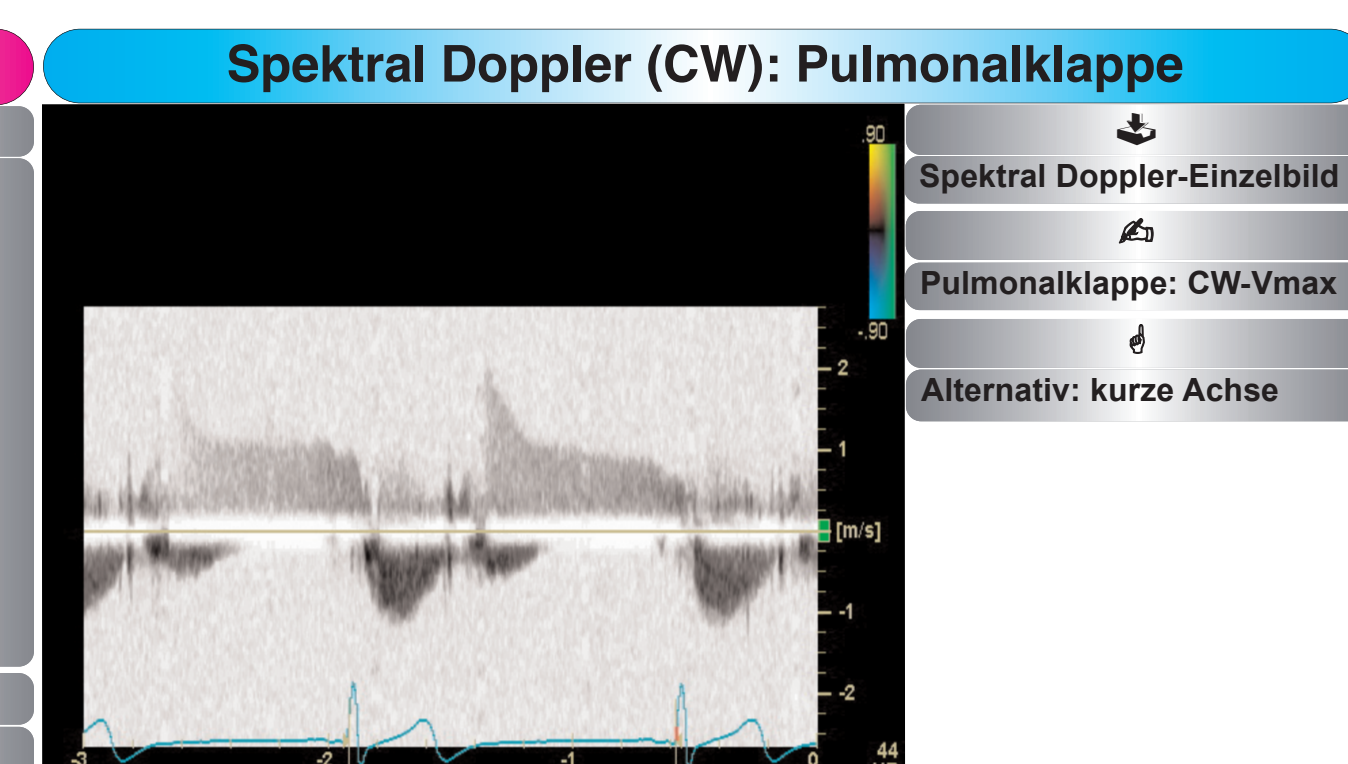

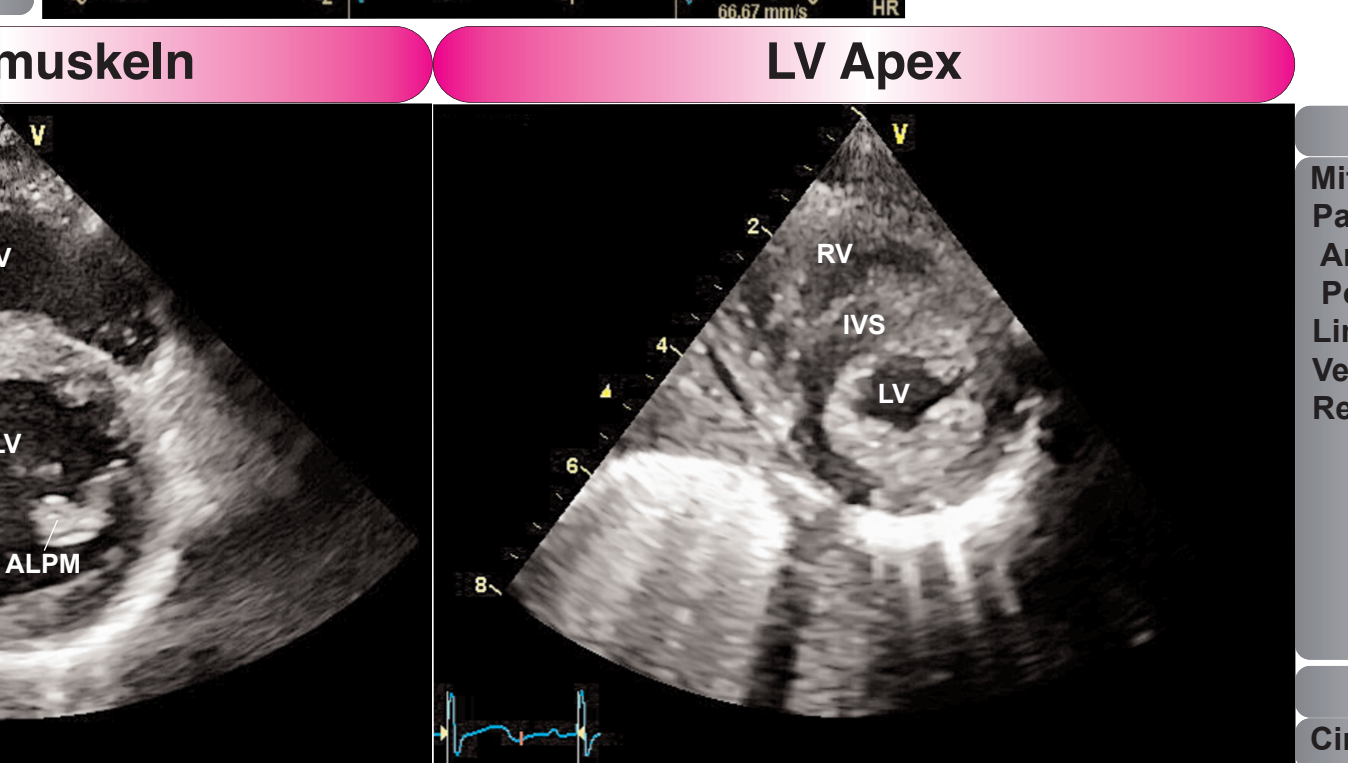

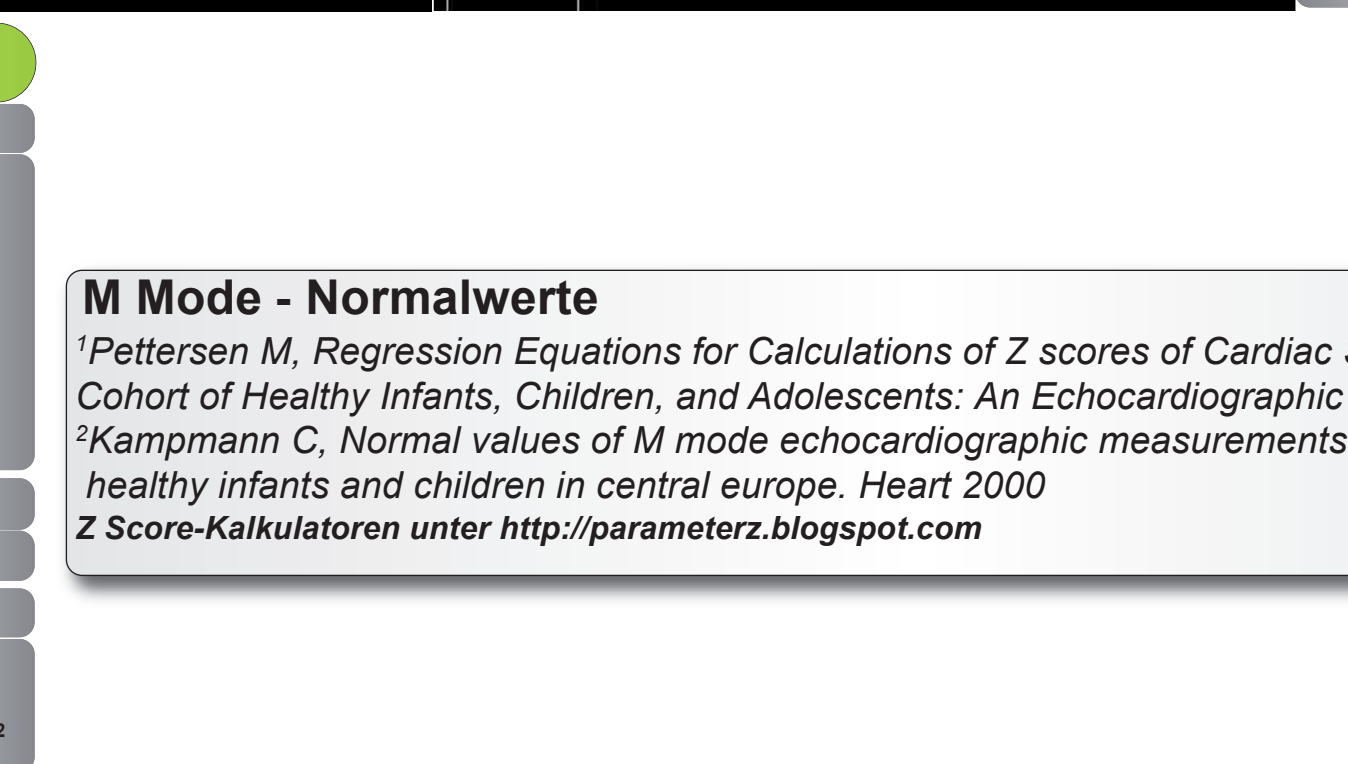

M Mode - Normalwerte
¹Pettersen M, Regression Equations for Calculations of Z scores of Cardiac Structures in a Large Cohort of Healthy Infants, Children, and Adolescents: An Echocardiographic Study. JASE 2008
²Kampmann C, Normal values of M mode echocardiographic measurements of more than 2000 healthy infants and children in central europe. Heart 2000
Z Score-Kalkulatoren unter <http://parameterz.blogspot.com>

Apikale Schnittebenen



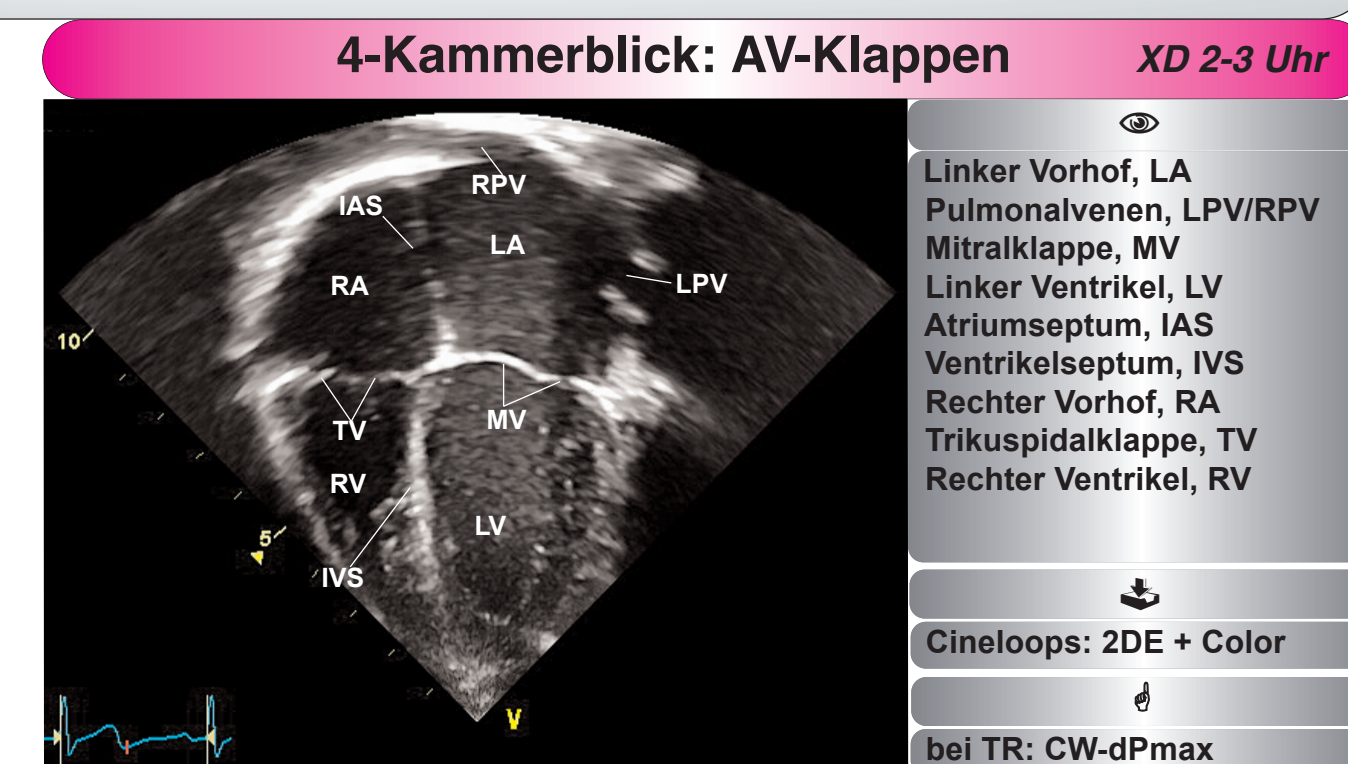

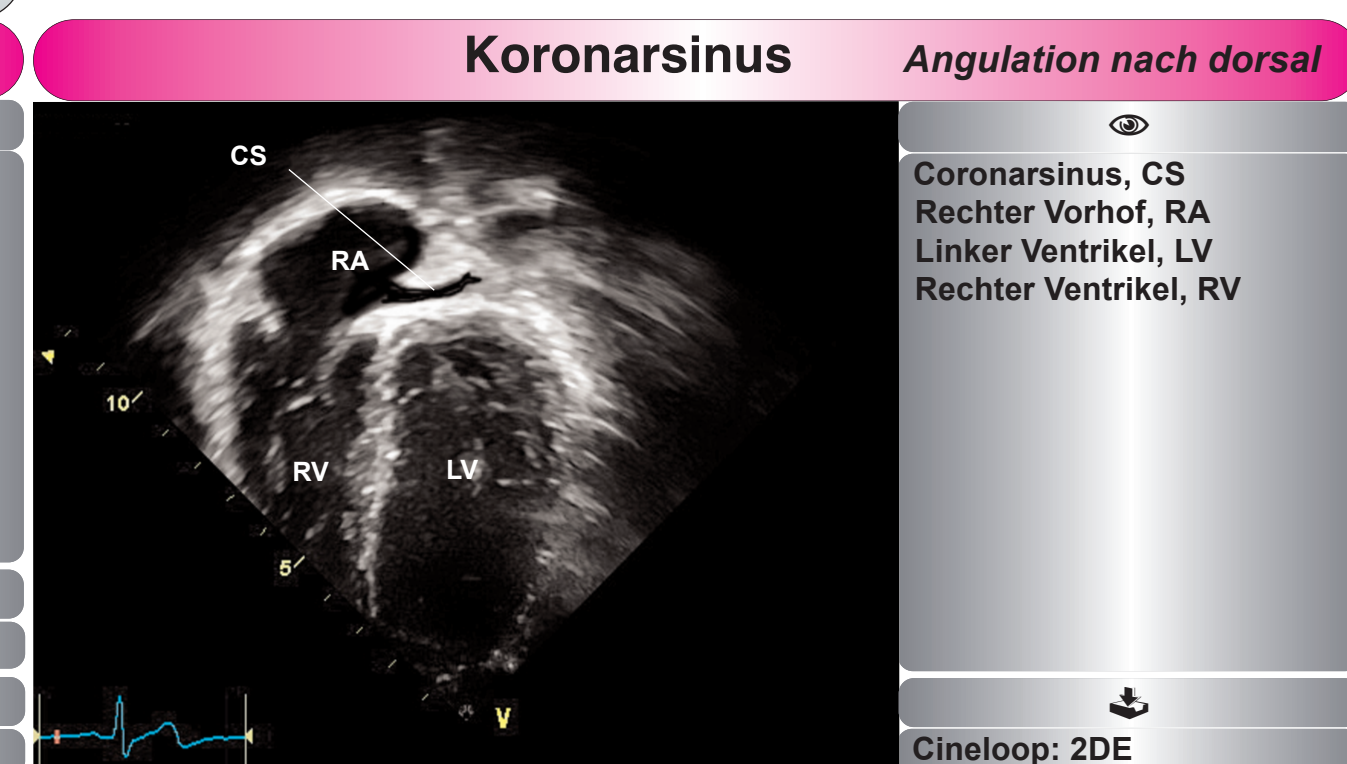

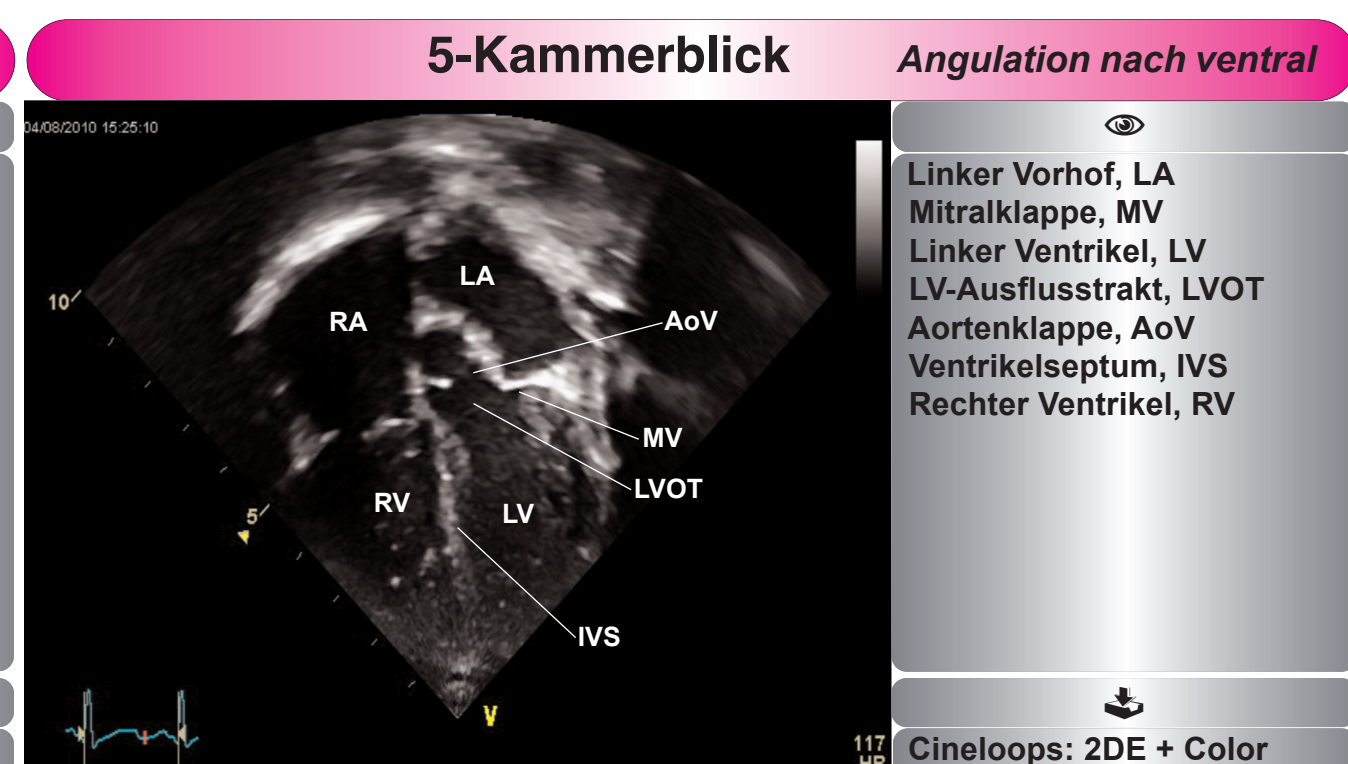

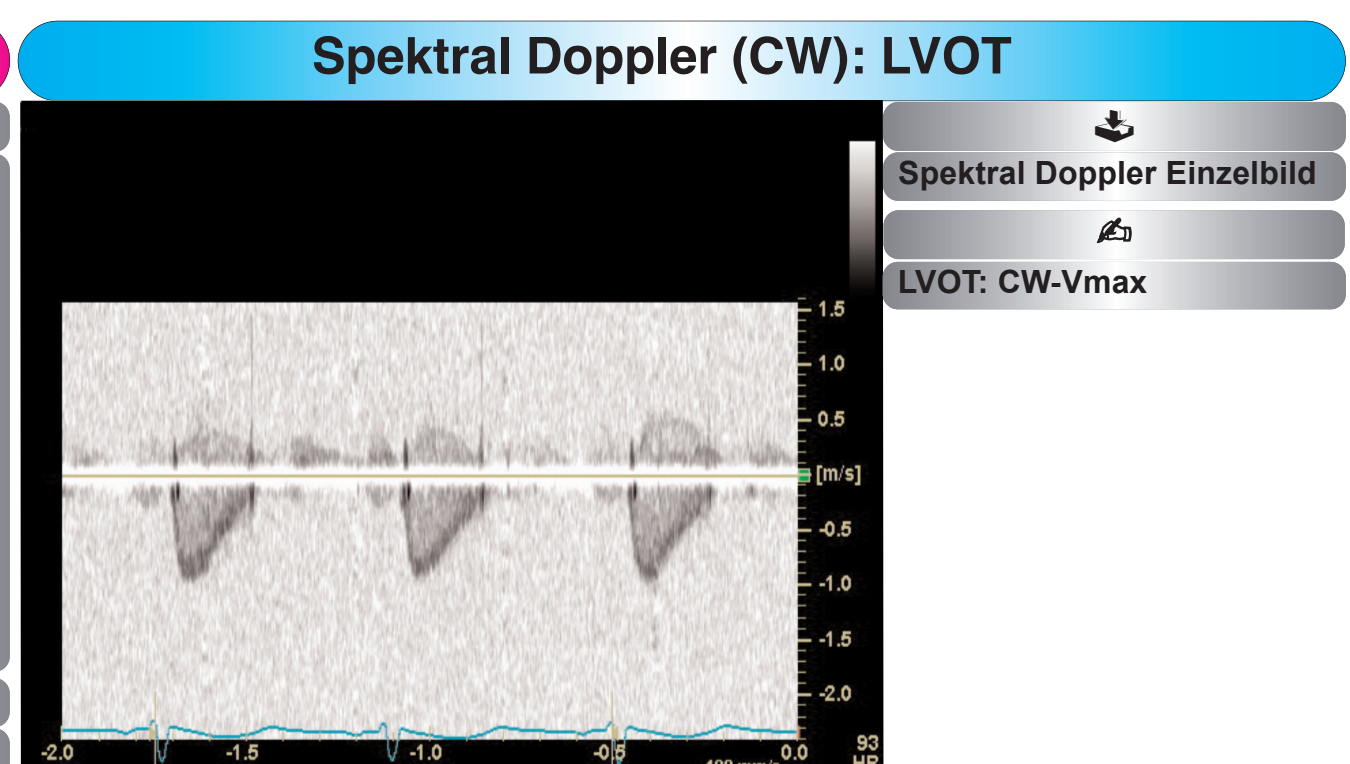

Subxiphoidale Schnittebenen



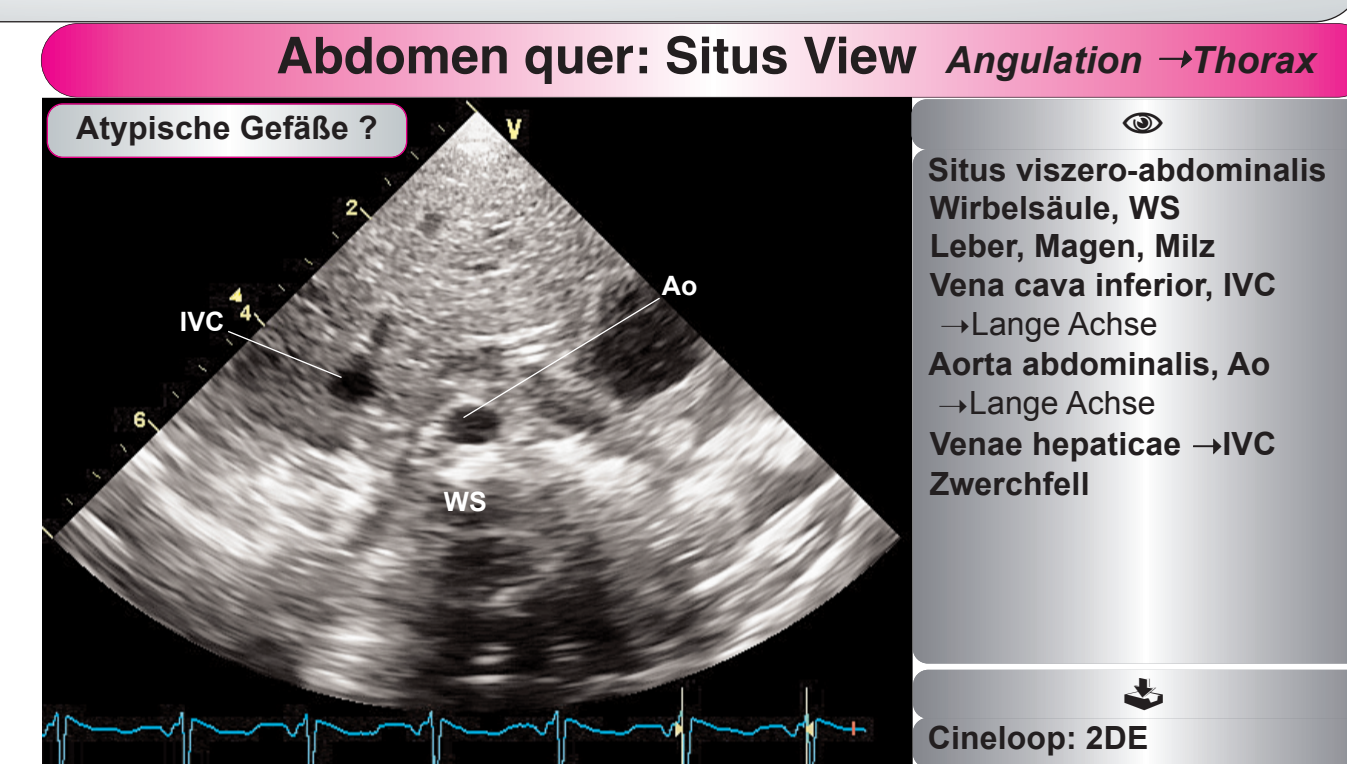

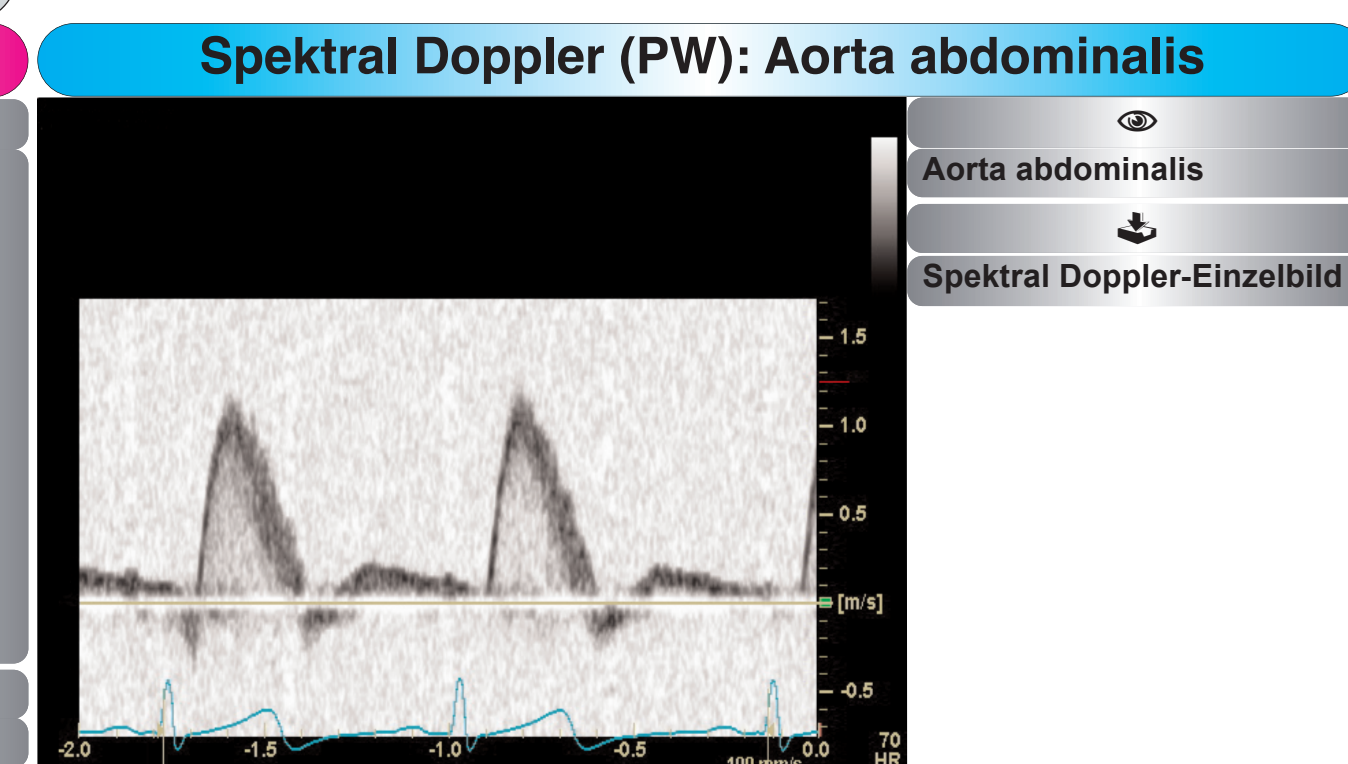

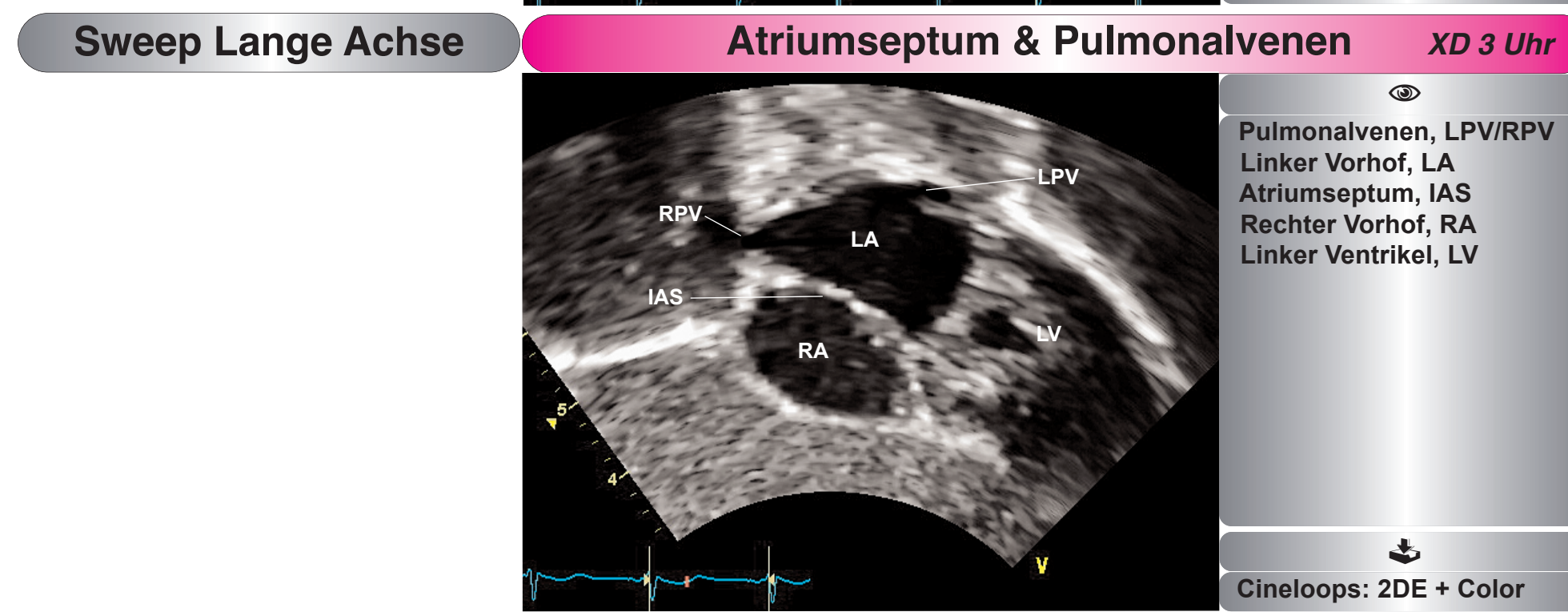

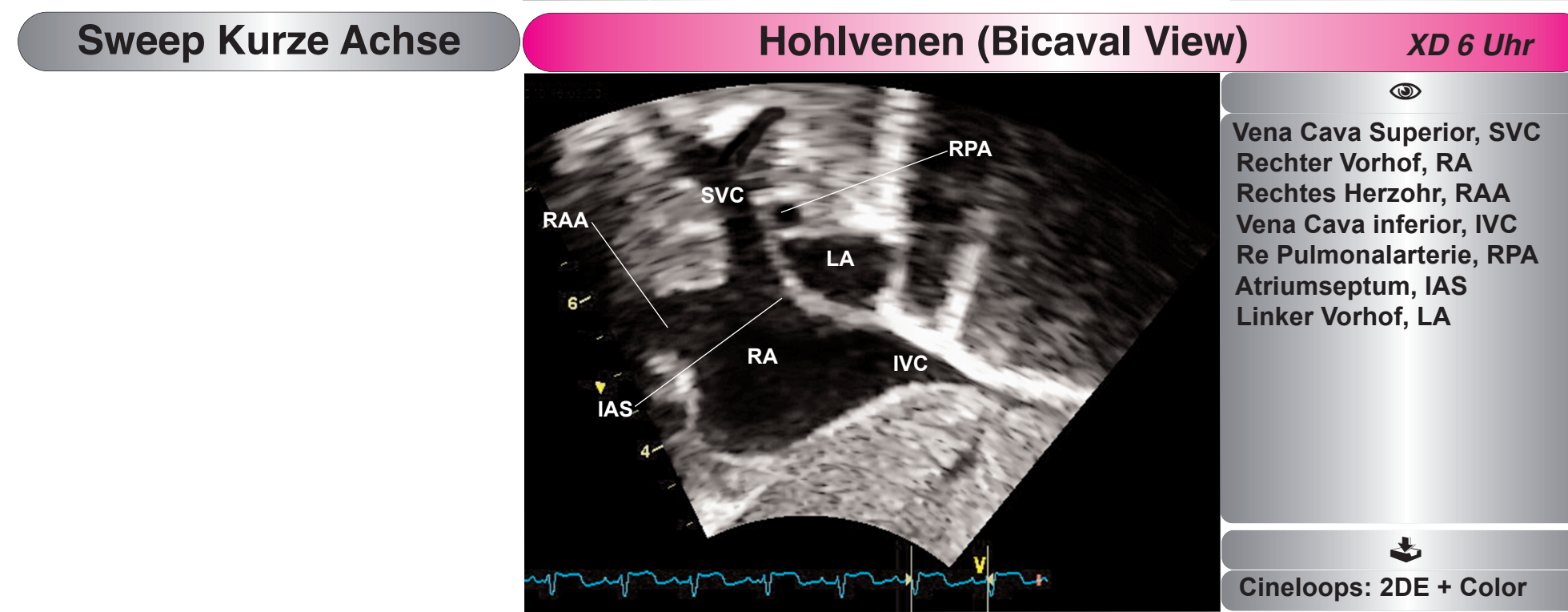

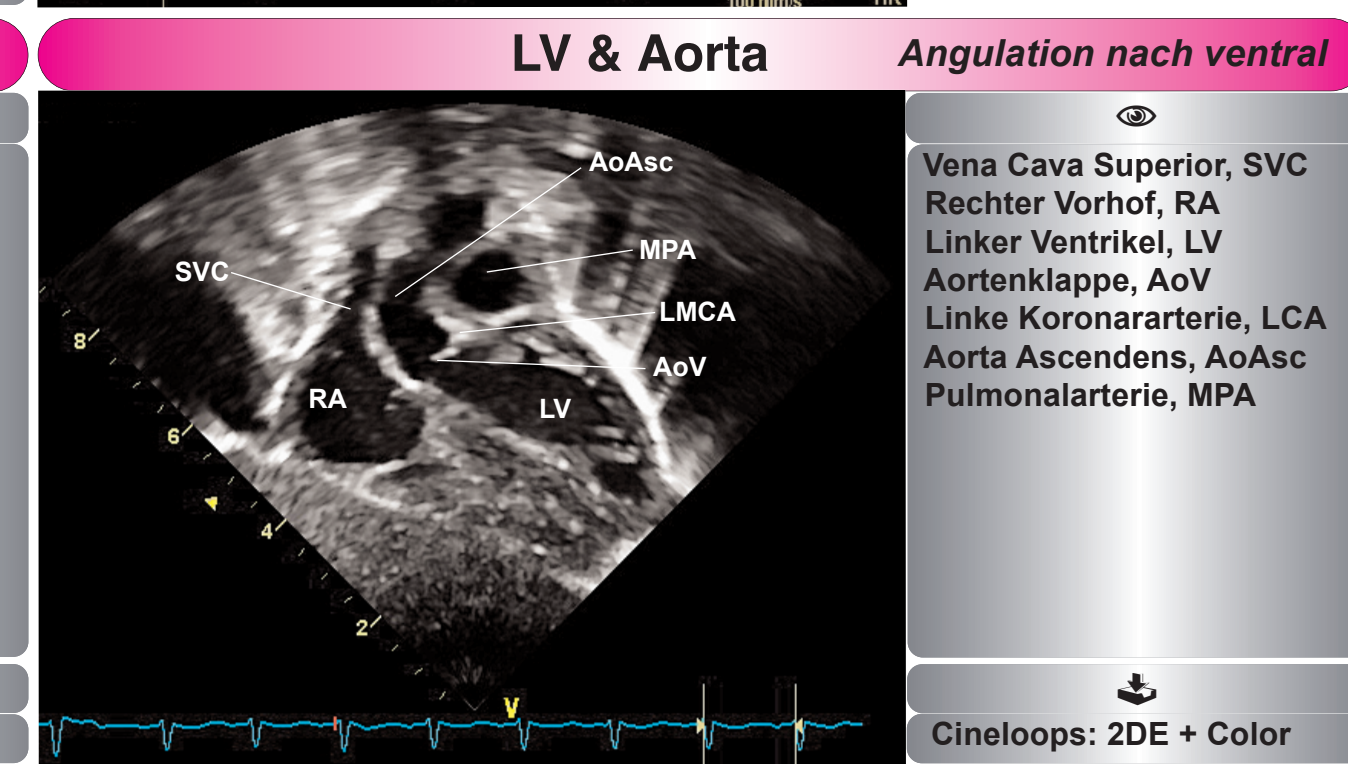

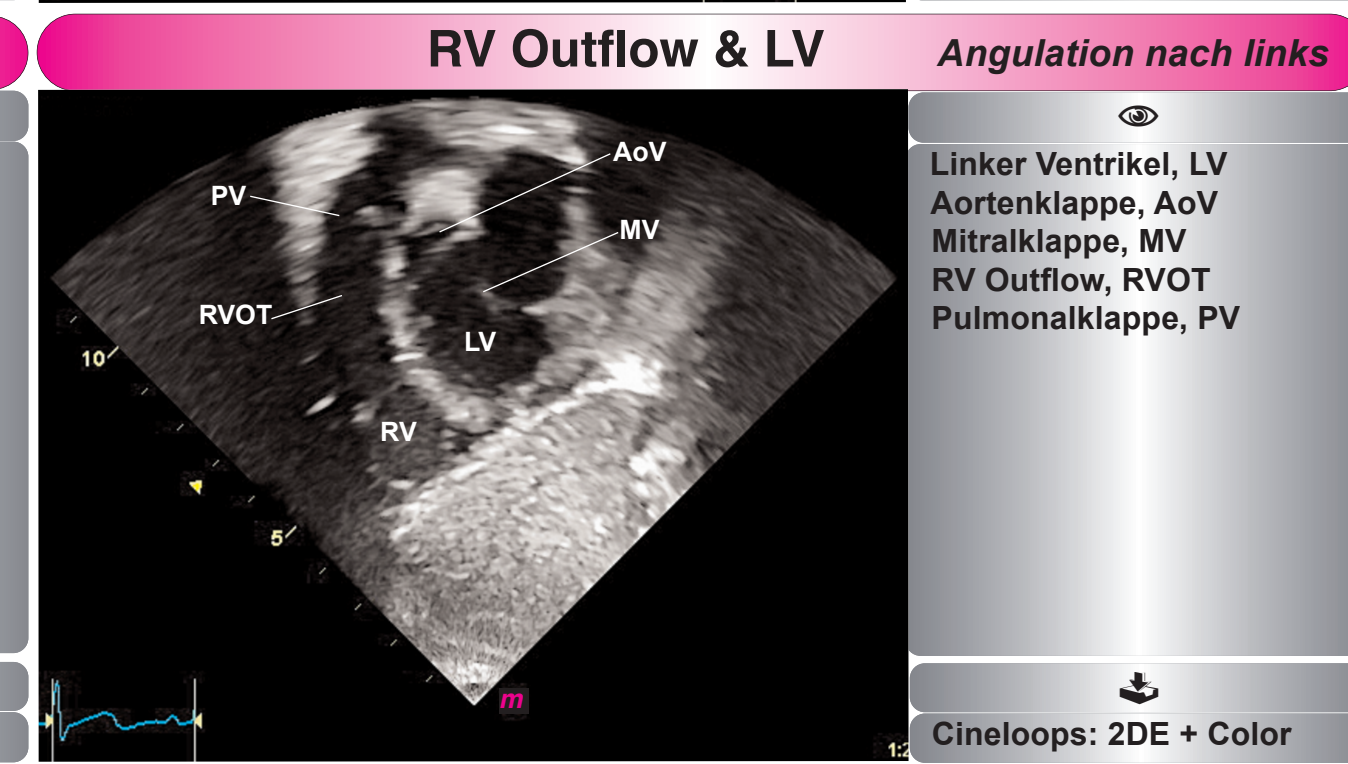

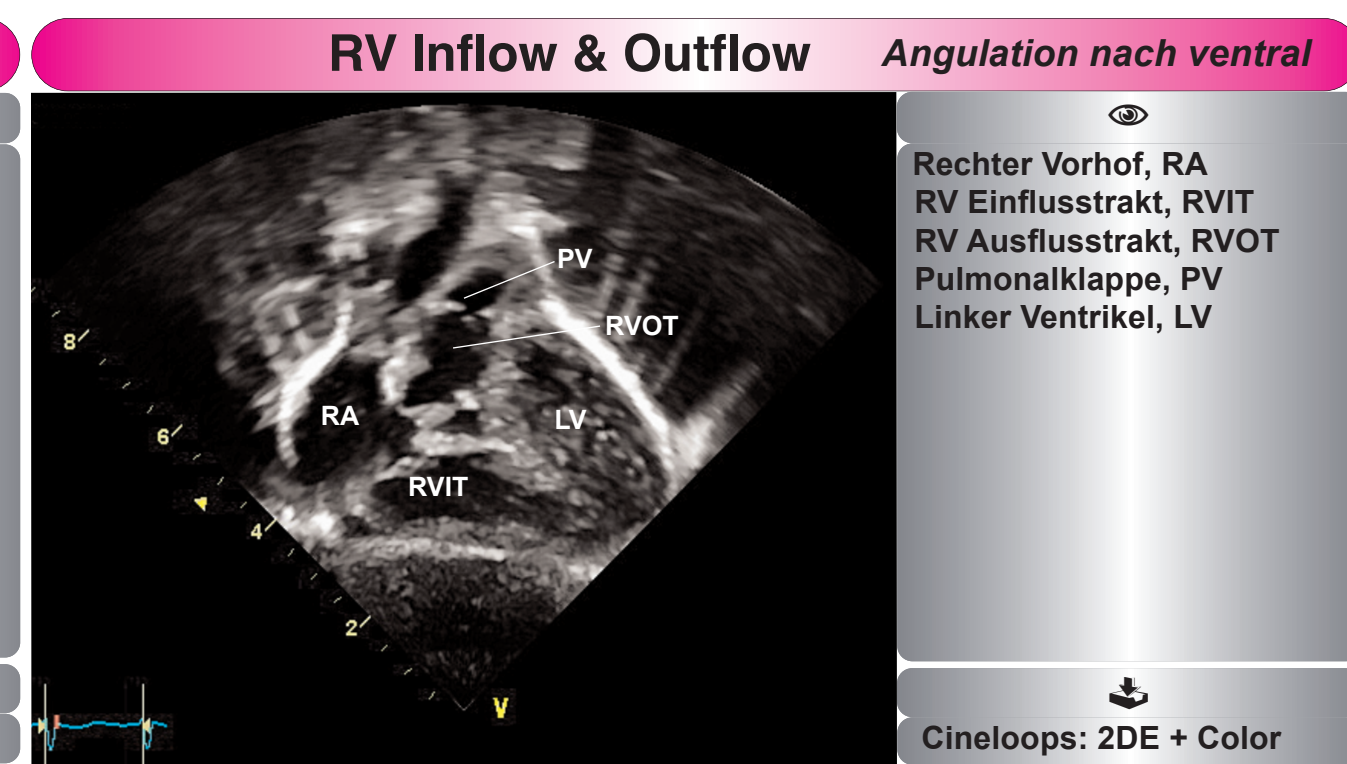

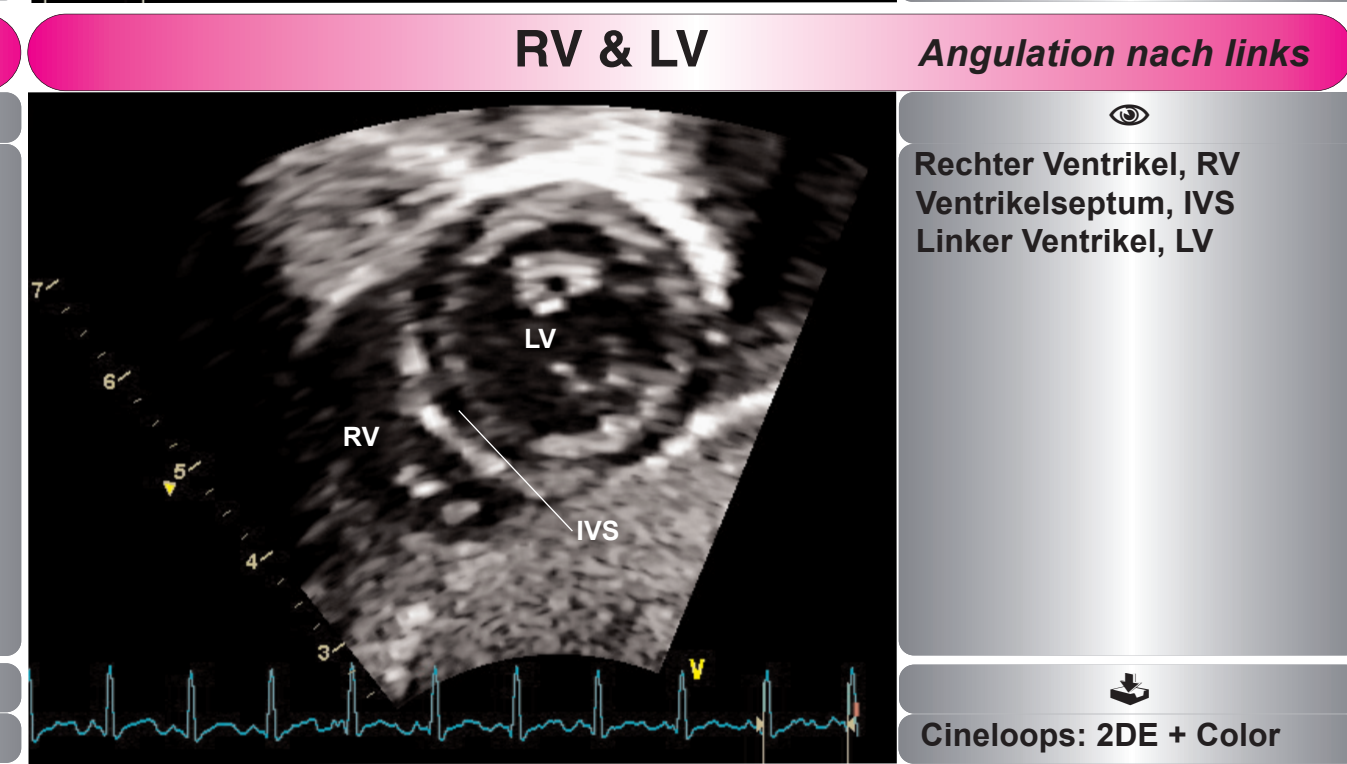

Literatur
Sahn D. Recommendations Regarding Quantitation in M-Mode Echocardiography. Circulation 1978
Lai W. Guidelines and Standards for Performance of a Pediatric Echocardiogram: A Report from the Task Force of the Council of the American Society of Echocardiography. JASE 2006
Lopez L. Recommendations for Quantification Methods During the Performance of a Pediatric Echocardiogram. JASE 2010
Mertens L. Standard Echocardiographic Protocol. HSC Toronto Echolab
Lai W. Echocardiography in Pediatric and Congenital Heart Disease. From Fetus to Adult. Blackwell Publishing 2009